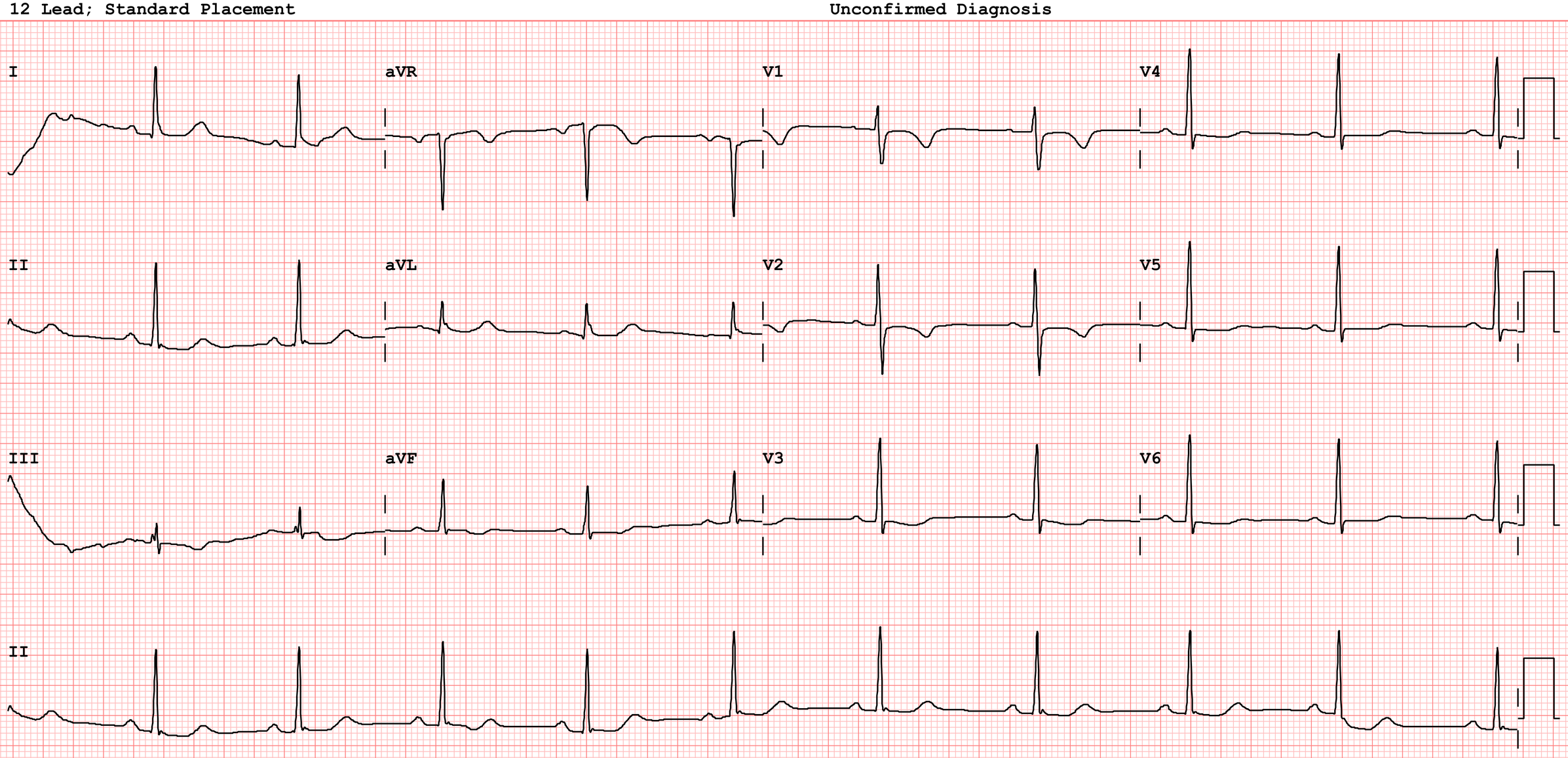
PANCHAGIRI YASHODA 22/10/2020 16:40:58

50 Years Female SRINIVASA HEART CENTRE,HNK,WGL.

Rate	61	. SINUS RHYTHM.....normal P axis, V-rate 50- 99
RR	984	. ABNORMAL R-WAVE PROGRESSION, EARLY TRANSITION.....QRS area>0 in V2
PR	177	. NONSPECIFIC T ABNORMALITIES, ANTERIOR LEADS.....T <-0.10mV, V2-V4
QRSD	89	. BASELINE WANDER IN LEAD(S) III,V1,V2,V3,V6
QT	438	
QTcB	442	
QTcF	440	
--AXIS--		
P	40	
QRS	36	
T	2	

- ABNORMAL ECG -

12 Lead; Standard Placement Unconfirmed Diagnosis



Device: Speed: 25 mm/sec Limb: 10 mm/mV Chest: 10.0 mm/mV F 60~ 0.15-150 Hz 100B CL P?